

Journal section: *Prosthetic Dentistry*  
Publication Types: *Review*

doi:10.4317/jced.53613  
<http://dx.doi.org/10.4317/jced.53613>

## The all-on-four treatment concept: Systematic review

David Soto-Peñaloza <sup>1</sup>, Regino Zaragoza-Alonso <sup>2</sup>, María Peñarrocha-Diago <sup>3</sup>, Miguel Peñarrocha-Diago <sup>4</sup>

<sup>1</sup> Collaborating Lecturer, Master in Oral Surgery and Implant Dentistry, Department of Stomatology, Faculty of Medicine and Dentistry, University of Valencia, Spain

Peruvian Army Officer, Stomatology Department, Luis Arias Schreiber-Central Military Hospital, Lima-Perú

<sup>2</sup> Dentist, Department of Stomatology, Faculty of Medicine and Dentistry, University of Valencia, Spain

<sup>3</sup> Assistant Professor of Oral Surgery, Stomatology Department, Faculty of Medicine and Dentistry, University of Valencia, Spain

<sup>4</sup> Professor and Chairman of Oral Surgery, Stomatology Department, Faculty of Medicine and Dentistry, University of Valencia, Spain

### Correspondence:

Unidad de Cirugía Bucal

Facultat de Medicina i Odontologia

Universitat de València

Gascó Oliag 1

46010 - Valencia, Spain

[miguel.penarrocha@uv.es](mailto:miguel.penarrocha@uv.es)

Received: 17/11/2016

Accepted: 16/12/2016

Please cite this article in press as: Soto-Peñaloza D, Zaragoza-Alonso R, Peñarrocha-Diago MA, Peñarrocha-Diago M. The all-on-four treatment concept: Systematic review. J Clin Exp Dent. (2017), doi:10.4317/jced.53613

### Abstract

**Objectives:** To systematically review the literature on the “all-on-four” treatment concept regarding its indications, surgical procedures, prosthetic protocols and technical and biological complications after at least three years in function.

**Study Design:** The three major electronic databases were screened: MEDLINE (via PubMed), EMBASE, and the Cochrane Library of the Cochrane Collaboration (CENTRAL). In addition, electronic screening was made of the ‘grey literature’ using the System for Information on Grey Literature in Europe - Open Grey, covering the period from January 2005 up to and including April 2016.

**Results:** A total of 728 articles were obtained from the initial screening process. Of these articles, 24 fulfilled the inclusion criteria. Methodological quality assessment showed sample size calculation to be reported by only one study, and follow-up did not include a large number of participants - a fact that may introduce bias and lead to misleading interpretations of the study results.

**Conclusions:** The all-on-four treatment concept offers a predictable way to treat the atrophic jaw in patients that do not prefer regenerative procedures, which increase morbidity and the treatment fees. The results obtained indicate a survival rate for more than 24 months of 99.8%. However, current evidence is limited due the scarcity of information referred to methodological quality, a lack of adequate follow-up, and sample attrition. Biological complications (e.g., peri-implantitis) are reported in few patients after a mean follow-up of two years. Adequate definition of the success / survival criteria is thus necessary, due the high prevalence of peri-implant diseases.

**Key words:** *All-on-four, all-on-4, tilted implants, dental prostheses, immediate loading.*

## Introduction

The “all-on-four” treatment concept was developed to maximize the use of available remnant bone in atrophic jaws, allowing immediate function and avoiding regenerative procedures that increase the treatment costs and patient morbidity, as well as the complications inherent to these procedures (1). The protocol uses four implants in the anterior part of complete edentulous jaws to support a provisional, fixed and immediately loaded prosthesis. The two most anterior implants are placed axially, whereas the two posterior implants are placed distally and angled to minimize the cantilever length, and to allow the application of prostheses with up to 12 teeth, thereby enhancing masticatory efficiency (2,3).

The original Brånemark surgical-prosthetic protocol advocated the placement of four implant fixtures for the restoration of a resorbed mandible and 6 implant fixtures on mandibles that demonstrated minimal to moderate resorption (4), as a prelude to the subsequent tendencies (2).

Immediate loading procedures for edentulous jaws have become widely popular among clinicians as well as among patients (5,6). High survival rates and a low incidence of complications demonstrate the predictability of implant treatment, regardless of the loading regimen involved (7,8). The challenge today is not to prove functionality but rather to develop simple and cost-effective protocols.

This all-on-four concept has been described by several studies and clinical reports, summarized in a previous review (9). However, at that time the main descriptions were limited to survival rates, implant failures and technical complications, with little emphasis being placed on biological complications such as peri-implant diseases, which are currently considered to be very frequent (10). There are gaps in the literature related mainly to the therapeutic indications, since no consensus has been established regarding surgical procedures and prosthetic protocols. The aim of this systematic review was to summarize and update the all-on-four treatment concept, as well as the surgical and prosthetic topics based on clinical studies offering results after a follow-up of at least 36 months.

## Material and Methods

The present systematic review was conducted based on the guidelines of Transparent Reporting of Systematic Reviews and Meta-Analyses – PRISMA Statement (12) (Moher *et al.* 2009).

### - Focus question

The focus question was established according to an adaptation of the PICO structured question, in this case applying a PEO (population, exposition, outcome) format, and considering the importance of including observational studies without a comparative group, such as single cohort studies. This approach is adequate for

performing qualitative systematic reviews in health interventions. The question format was established as follows: “In edentulous patients or with severely resorbed jaws that receive dental implants for immediate full-arch implant-supported restorations following the all-on-four concept in the mandible or maxilla, what are the most frequent clinical indications, surgical procedures, prosthetic protocols and complications?”

P (population): Edentulous patients with atrophic maxilla.

E (exposition): Placement of four implants with immediate loading of a prosthesis following the all-on-four concept.

O (outcome):

O 1: Treatment indications, surgical procedures, prosthetic protocols (loading time, prosthetic material, abutment, type of fixation, occlusal control).

O 2: Technical complications (prosthesis fracture, abutment fracture, screw fracture or losses).

O 3: Biological complications (mucositis, peri-implantitis, implant failure).

### - Information sources and data extraction

Electronic and manual literature searches were conducted by two independent reviewers (DSP, MPD), while another two reviewers independently extracted the data from studies (DSP, RZA). Publications that did not meet the inclusion criteria were excluded. In the case of disagreement, consensus was reached through discussion with a fourth reviewer (MPD).

### - Screening process

The three major electronic databases were screened: MEDLINE (via PubMed), EMBASE, and the Cochrane Library of the Cochrane Collaboration (CENTRAL). In addition, electronic screening was made of the ‘grey literature’ at the System for Information on Grey Literature in Europe - Open Grey (<http://www.opengrey.eu/>), as recommended by the AMSTAR (quality assessment of systematic reviews) guidelines (13). The search contemplated papers published without language restrictions from January 2005 up to and including April 2016. The search strategy included a combination of the controlled terms (MeSH and Emtree), and keywords were used whenever possible in an attempt to obtain the best search results. In addition, other terms not indexed were used. As a complement, a manual search of main primary source related topics was performed, and the reference lists of definitely included articles were consulted to find possible eligible studies. The following search strategy was carried out:

PEO search: (((edentulous atrophic maxilla OR edentulous OR alveolar ridge atrophy OR atrophy maxilla OR atrophic maxilla OR atrophic mandible OR atrophied maxilla OR “Jaw, Edentulous”[Mesh] OR “Alveolar Bone Loss”[Mesh] OR “Mouth, Edentulous”[Mesh] OR edentulous mandible OR edentulous jaw))) AND (((fixed implant prosthesis OR immediate function OR full-arch

fixed dental prostheses OR cross-arch fixed dental prosthesis OR screw fixed prostheses OR “Dental Implant-Abutment Design”[Mesh] OR inclined abutment OR angulated abutment OR straight abutment OR All-on-4 (R) OR all-on-4 concept OR all-on-4 surgery OR all-on-4 OR all-on-four OR all on four OR all on 4 OR four dental implants OR 4 dental implants OR dental AND (tilted implants OR axial implants OR distal tilted implants OR distal angulated implants OR distal inclined implants OR distal angle implants OR axial dental implants OR axially implants))) OR ((all-on-4 AND (“Immediate Dental Implant Loading”[Mesh] OR “Dental Implants”[Mesh] OR immediate loading OR early loading OR cad-cam OR cad/cam technology OR nobelguide OR guided surgery OR guided implant placement OR flapless implant surgery OR post-extractive implants)))) AND ((“Immediate Dental Implant Loading”[Mesh] OR “Dental Implants”[Mesh] OR loading protocol OR immediate loading OR early loading OR surgical protocol OR surgical procedure OR post-extractive implants OR surgical complication OR “Postoperative Complications”[Mesh] OR biological complication OR biological complications OR “Peri-Implantitis”[Mesh] OR peri implantitis OR peri-implant mucositis OR periimplant mucositis OR “Stomatitis”[Mesh] OR “Dental Restoration Failure”[Mesh] OR technical complications OR technical complication OR abutment fracture OR dental prostheses fracture OR acrylic fracture OR screw loss OR screw fractures OR dental implant failure OR “Computer-Aided Design”[Mesh] OR cad/cam technique OR cad-cam OR nobelguide OR “Surgery, Computer-Assisted”[Mesh] OR guided surgery OR guided surgery OR guided implant placement)).

#### - Risk of bias and quality assessment

Two reviewers (DSP and RZA) designed and assessed the proposal for the present project to ensure compliance with the PRISMA guideline in order to avoid risk of bias and provide a high level of evidence. PRISMA consists of a 27-item checklist and a four-phase flow diagram (12). Two independent reviewers (DSP and RZA) evaluated all the included articles.

The methodological quality of observational studies was assessed with the Newcastle-Ottawa Scale (14), and the Cochrane Collaboration tool for assessing the risk of bias was employed for the assessment of randomized controlled trials (RCTs).

For each aspect of the quality assessment, the risk of bias was scored following the recommendations of the Cochrane Handbook for Systematic Reviews of Interventions 5.1.0 (<http://handbook.cochrane.org>). The judgment for each entry consisted of recording “yes” (low risk of bias), “no” (high risk of bias) or “unclear” (either lack of information or uncertainty over the potential for bias). We considered three out of the 6 domains in the Cochrane risk of bias tool as key domains (15). At study

level, studies were judged to be at “low” risk of bias if there was adequate sequence generation, allocation concealment and blinding (operators and participants). If one or more criteria were not met, the study would be considered at “high” risk of bias. Study quality was rated on a scale from 0 (high risk of bias) to 9 (low risk of bias). In cohort studies, each item of the scale could be awarded one point. Only the item comparability could be awarded two points for a maximum of two adjusted confounders in the analysis. The studies were considered to be at high risk of bias in the case of a summarizing star score of  $\leq 6$ , and at low risk of bias in the case of a score of  $> 6$ . Disagreements between the reviewers in relation to quality assessment were resolved by consensus or by consulting a third reviewer. Quality is based upon the number of stars reached.

#### - Eligibility criteria

Articles were included in this systematic review if they met the following inclusion criteria: systematic reviews, randomized clinical trials, controlled clinical trials, prospective and retrospective cohort studies and case series; only studies involving human individuals, aimed at showing efficacy of the all-on-four treatment concept, including  $\geq 10$  patients, with a minimum follow-up of three years, and reporting data related to treatment indication, surgical procedures, prosthetic protocols and complications (prosthetic and biological) associated to the all-on-four protocol.

Case reports, literature reviews, letters or comments to the editor, expert reports, in vitro and animal studies, as well as finite element studies or biomechanical tests were excluded from the present systematic review. Additionally, studies that assessed simultaneous implant placement with sinus lifting or regenerative procedures, zygomatic implants or the placement of more than four dental implants, without distal tilted implants following the all-on-four concept, as well as studies that did not evaluate immediate loading or applied loading more than one week after implant placement, were excluded.

#### - Data synthesis

The extracted data were stratified and expressed in chronological order according to publication date; data synthesis was based on evidence tables; and a descriptive summary was produced to obtain information related study variations (characteristics and results). If a study did not report raw data related to survival rates or implant failure, or prosthetic and biological complications, but did offer percentages regarding outcomes of interest, the summary was converted as required.

## Results

### - Study screening

A total of 728 articles were obtained from the initial screening process: Medline - PubMed (n=177), EMBA-SE (n=112), the Cochrane Library (n=439) and Open-

Grey (n=5). In addition, 5 titles were obtained through manual searching (references list and primary sources). Of these publications, 31 were identified as potentially eligible articles through screening by titles and abstracts. The full-text articles were subsequently obtained and thoroughly evaluated. As result, 24 articles fulfilled the inclusion criteria and were finally included in the present systematic review (Fig. 1). While information related to the excluded articles (with reasons) is presented in (Table 1).

- Included studies

Finally one randomized clinical trial was included (RCT)

(16), 9 prospective studies (5 prospective single cohort studies (5,17-20) and 4 prospective case series (21-24)), and 14 retrospective studies (7 retrospective cohort studies (25-31) and 7 retrospective case series (32-38)).

- Methodological quality of the included studies

The 24 studies included in the present systematic review were prospective and retrospective observational studies, with only one experimental study (16) assessing the all-on-four treatment concept (Fig. 2). Substantial inter-rater agreement was obtained according to the Cohen kappa test,  $k = 0.78$  (95% confidence interval 0.58-

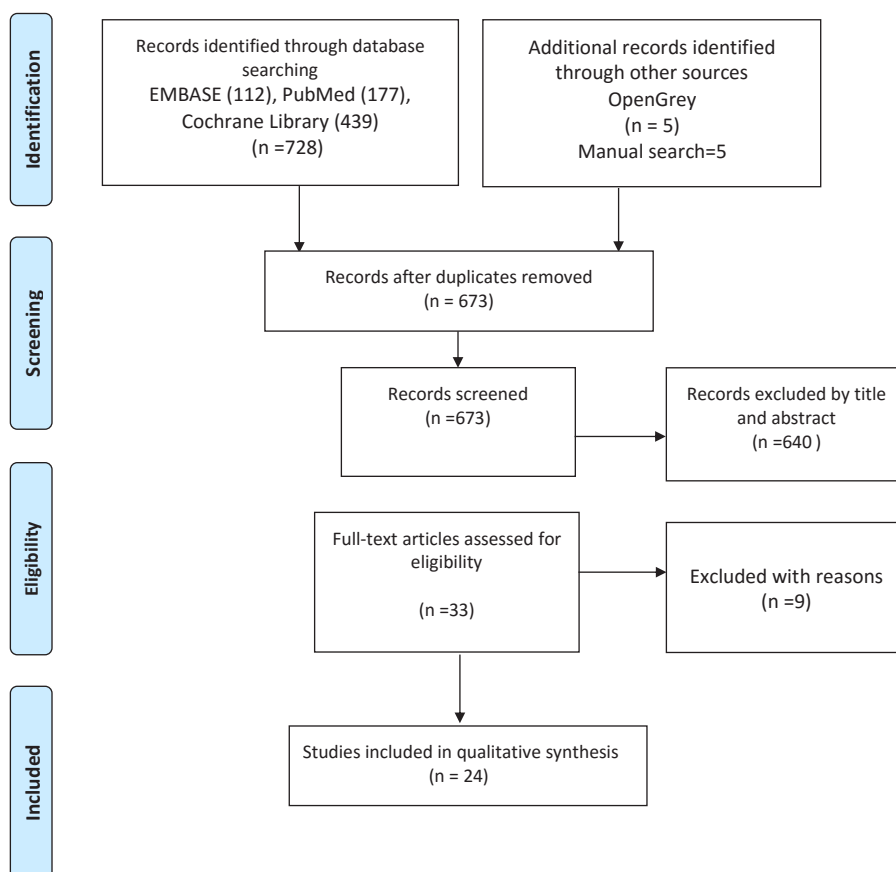

Fig. 1. PRISMA flowchart of searching and selection process of titles during systematic review.

Table 1. Articles excluded (with reasons) in the present systematic review.

Author/Year	Reasons
Gherlone <i>et al.</i> (65,66) 2015,2016	-Out of topic, digital impression techniques
Jensen <i>et al.</i> (67) 2014	-All-on-4 including zygomatic dental implants
Krennmair <i>et al.</i> (68,69) 2016,2013	-Not immediate loading protocol (submerged approach), 24 months follow-up
Hinze <i>et al.</i> (70) 2011	-12 month follow-up survival rates
Hjalmarsson <i>et al.</i> (71) 2011	-Not All-on-4 treatment concept (out of topic)
Agliardi <i>et al.</i> (72)	-Not All-on-4 treatment concept (out of topic)
Rosen <i>et al.</i> (74) 2007	-Not All-on-4 treatment concept (out of topic)





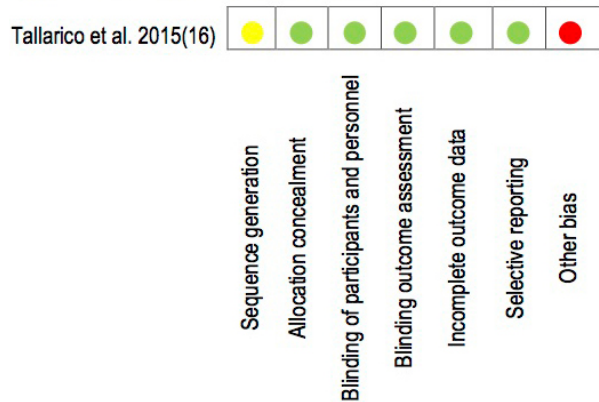

**Fig. 2.** Cochrane Assessment Tool of Risk of Bias for RCT. Low risk of bias (green); high risk of bias (red), unclear risk of bias (yellow).

0.86), based on the Landis & Koch scale (41).

Both longitudinal and retrospective cases series were methodologically treated as single cohort studies, due the fact that they evaluated only one type of treatment or exposure, without a comparator group.

In this manner, in 13 studies presenting a high risk of bias, the lack of methodological quality was related to incomplete follow-up, with attrition of clinical data, that could prove misleading on interpreting the results. All studies reported clear inclusion and exclusion criteria. The included studies were designed as single treatment studies. The quality assessment is summarized in table 2.

Only one study performed a sample size calculation (28). Calibration of the examiners was poorly described in the articles, and while some authors mentioned blinding of the evaluator, none described the way in which this was established. Only one study reported complete follow-up without sample attrition (16).

- Treatment indications

- Ridge condition, bone quality assessment and need for bone regeneration

The main treatment indication was an atrophic jaw or edentulous maxilla, with or without remnant hopeless tooth. Some studies considered as indication patient reluctance to undergo regenerative procedures such as sinus lift or bone grafts allowing implant placement in the posterior atrophic jaw (5,29,33).

Bone quality was assessed according to the criteria established by Lekholm & Zarb in 1985 (39) in some studies (6,22,26,35).

In the publication by Lopes *et al.* (24), the patients were classified according to the degree of surgical difficulty based on the residual ridge dimensions – difficulty being scored as low (residual ridge > 5 mm wide), moderate (irregular residual ridge 4–5 mm wide) or high (irregular residual ridge < 4 mm wide). In turn, Tallarico *et al.* (16), based on the Cawood & Howell classification, considering discrepancies in the degree of resorption as indication criteria.

- Indication of immediate loading and related insertion torque:

In relation to the indication of implant insertion to allow immediate rehabilitation, specific procedures were adopted for increasing primary stability of the implants during site preparation, such as the under-preparation of bone, dependent upon the bone strength observed during initial drilling (5,18,19,21,26). To allow immediate rehabilitation, the implants were inserted with a final torque of between 30-50 Ncm.

Moreover, two reports placed importance on jaw width and height in the interforaminal crest area as an indication on placing implants, these reports describe, a minimum required height of 6 mm, and at least >5 mm width and >8 mm height, respectively (21,22).

In the present systematic review, most authors considered the inclusion of healthy patients, compatible with an American Association of Anesthesiology (ASA) score of ASA I or II. However, some studies did not report this aspect related to patient surgical risk as an indication (16,18,19,26). Treatment indications were summarized in table 3.

- Surgical procedures

- Sedation, incision and surgical anatomical reference

Prior to surgery, all authors used local anesthesia based on the infiltration technique, and some authors moreover used sedation with local anesthesia (5,17,18,25-27-,29,32,37). On other hand, regarding the incision approach, a crestal incision was performed in both the maxilla and mandible, from the first molar to the same piece on the contralateral side.

Moreover, some authors perform a vertical distal incision in the maxilla to relieve the flap (5,19,25). However, when a guided surgical approach was programmed, the authors placed a computer-designed prosthetic splint with subsequent implant placement following a flapless technique (23,24,31).

Once incision and detachment were performed, and as a safety measure or as a way to orientate placement of the distal jaw implants, some authors made a window in the maxillary sinus, locating the mesial wall (5,20,25-27,37). The same procedure was used in the jaw until reaching the emergence of the mental nerve (21,26).

- Guided surgery

Of all the included studies, 17 used some kind of surgical guide to drill the implant bed in an attempt to secure optimal insertion with adequate inclination (16-24,26-31,37,38). Of the different types of guided surgery, the most widely used option was the Nobel Biocare System (16,21,29,38). Another commonly used tool was the all-on-four guide (21).

Some authors drilled a bed 2 mm in diameter on the midline, in the center of the ridge, to position implants both in the maxilla and mandible (23,26). In all studies describing hopeless or remnant teeth in the arch, these were

**Table 2.** Methodological Quality Assessment of Non-Randomized Studies - Newcastle Ottawa Scale.

Author/year	Selection				Comparability	Outcome			Total, Score (0-9)	
	Representativeness of the exposed cohort	Selection of the non-exposed cohort (cohort)	Ascertainment of exposure (cohort)	Outcome of interest was not present at start of study (cohort)	(Control for important or additional factor)	Assessment of outcome (cohort)	Follow up long enough for outcomes to occur (Cohort)	Adequacy of follow-up of cohorts		
Capelli <i>et al.</i> 2007	b*	b	c	a*	a*	d	a*	c	4	High
Francetti <i>et al.</i> 2008	b*	b	a*	a*	a*	a*	a*	c	6	High
Agliardi <i>et al.</i> 2010	b*	b	a*	a*	ab**	a*	a*	c	7	Low
Butura <i>et al.</i> 2011	a*	b	a*	a*	a*	b*	a*	a*	7	Low
Maló <i>et al.</i> 2011	b*	b	d	a*	ab**	b*	a*	c	6	High
Cavalli <i>et al.</i> 2012	a*	b	b*	a*	b*	a*	a*	c	5	High
Crespi <i>et al.</i> 2012	a*	b	a*	a*	a*	a*	a*	d	6	High
Francetti <i>et al.</i> 2012	a*	b	a*	a*	ab**	a*	a*	c	7	Low
Maló <i>et al.</i> 2012	a*	b	a*	a*	a*	b*	a*	c	6	High
Babbush <i>et al.</i> 2013	a*	b	d	a*	b*	d	a*	c	3	High
Di <i>et al.</i> 2013	a*	b	a*	a*	a*	a	a*	c	5	High
Balshi <i>et al.</i> 2014	b*	b	d	b	a*	b*	a*	c	4	High
Ayna <i>et al.</i> 2015	b*	b	a*	a*	b*	a*	a*	a*	7	Low
Browaeys <i>et al.</i> 2015	b*	b	a*	a*	ab**	a*	a*	b*	8	Low
Francetti <i>et al.</i> 2015	b*	b	a*	b	b*	a*	a*	c	5	High
Lopes <i>et al.</i> 2015	b*	b	a*	a*	a*	a*	a*	c	7	Low
Maló <i>et al.</i> 2015	b*	b	a*	a*	a*	a*	a*	c	6	High
Maló <i>et al.</i> 2015	a*	b	b*	a*	ab**	a*	a*	a*	7	Low
Malo <i>et al.</i> 2015	a*	a*	a*	a*	b*	a*	a*	a*	8	Low
Tallarico <i>et al.</i> 2015	b*	b	b*	a*	b*	a*	a*	c	6	High
Babbush <i>et al.</i> 2016	b*	b	b*	b	a*	a*	a*	c	5	High
Niedermaier <i>et al.</i> 2016	a*	a*	b*	a*	ab**	a*	a*	c	8	Low
Sannino <i>et al.</i> 2016	b*	a*	a*	a*	a*	b*	a*	a*	8	Low

removed before implant placement.

- Bone ridge regularization, distal implant angulation and insertion torque

Regularization of the bone crest was performed if considered opportune by the operator in dentate patients undergoing tooth extraction in the same surgery (17,19,20,30,32-34). Regarding distal implant placement, we found similar inclinations among studies. However, Capelli *et al.* (2007)(25) reported that implants were placed angled a maximum of between 25° and 30°. Many authors placed the distal implants with an angulation of 30° (5,16,17,19,24,26,27,29,30,32,33,38). Maló *et al.* (2015) (28,37) reported distal implant placement at 30° degrees, though in some cases they reached an inclination of up to 45° degrees, depending on the situation and anatomical location - in coincidence with other authors (18-20,22,31). The insertion torque of the implants described in the studies varied between

25 and 50 Ncm. Three authors described a torque of 30 Ncm (25,27,30,37), while 10 authors applied a torque of between 32 and 37 Ncm (18,20,22,26,34,38). In turn, other studies reported a torque between 40 and 50 Ncm (17,19,21,32,33), though few authors inserted the implants with a torque of 50 Ncm (5,23). However, no studies suggested the use of resonance frequency analysis to evaluate dental implant stability (e.g., Ostell).

- Implant length and diameter

The length and diameter of the implants - either axial or angled in maxilla or mandible - described in relation to this technique varied among the different studies analyzed. The shortest length, described by Malo *et al.* (2015) (27), was 7 mm, with a survival rate of 95.4% at three years, while the longest implant length was 18 mm (5,18,32). The average length used in the studies was 10 mm. In turn, the smallest reported diameter was 3.3 mm (16,26), with a maximum of 5 mm, described by Nieder-

**Table 3.** Treatment indications related to bone quality assessment and health conditions.

Author	Year	Location	Patient N°	Ridge condition	Bone Quality Assessment	Need to bone regeneration	Reluctant to bone regeneration	Interforaminal bone width/height	Insertion Torque for immediate loading Ncm	Under-preparation/Standard preparation at implant site	Pre-surgical Assessment
Capelli <i>et al.</i>	2007	both	65	Severe atrophy	N/A	Yes	N/A	N/A	30	N/A	ASA-I,II
Francetti <i>et al.</i>	2008	Jaw	68	Edentulous	Lekholm & Zarb	Yes	N/A	N/A	≥ 30	N/A	ASA-I,II
Agliardi <i>et al.</i>	2010	both	173	Atrophic/Edentulous / hopeless teeth	Lekholm & Zarb	Yes	Yes	N/A	40-50	Avoiding countersink	ASA-I,II
Butura <i>et al.</i>	2011	Jaw	219	Dentate/edentulous	N/A	Yes	N/A	N/A	N/A	N/A	ASA-I,II
Maló <i>et al.</i>	2011	both	245	Edentulous	N/A	N/A	N/A	N/A	32	Specific procedures	N/A
Cavalli <i>et al.</i>	2012	maxilla	34	Extremely resorbed maxilla	N/A	Yes	Yes	N/A	40-50	Standard procedures	ASA-I,II
Crespi <i>et al.</i>	2012	both	36	Severe atrophy/Edentulous/hopeless teeth	N/A	N/A	N/A	N/A	40	In soft bone	N/A
Francetti <i>et al.</i>	2012	both	47	Edentulous/hopeless teeth	Lekholm & Zarb	N/A	N/A	Height 6mm	40-50	Specific procedures	ASA-I,II
Maló <i>et al.</i>	2012	maxilla	242	Edentulous maxilla	N/A	N/A	N/A	N/A	35	depending bone density	N/A
Babbush <i>et al.</i>	2013	both		Severe horizontal atrophy	N/A	Yes	N/A	N/A	35	N/A	ASA-I ,II
Di <i>et al.</i>	2013	both	69	Completely edentulous arches and dentate arches with terminal dentition	N/A	N/A	N/A	N/A	35	N/A	ASA-I ,II
Balshi <i>et al.</i>	2014	both	152	Edentulous jaws	N/A	N/A	N/A	N/A	N/A	N/A	ASA-I ,II
Ayna <i>et al.</i>	2015	Jaw	29	Edentulous mandibles	N/A	N/A	N/A	width >5 mm / height > 8	35	N/A	ASA-I ,II
Browaeys <i>et al.</i>	2015	both	20	Extremely resorbed maxilla or mandible	N/A	N/A	N/A	N/A	50	N/A	ASA-I ,II
Francetti <i>et al.</i>	2015	both	86	Patients with full-arch rehabilitations	N/A	N/A	N/A	N/A	36	N/A	ASA-I ,II
Lopes <i>et al.</i>	2015	both	23	Totally edentulous sufficient bone volume	N/A	N/A	N/A	N/A	N/A	N/A	ASA-I ,II
Maló <i>et al.</i>	2015	maxilla	43	Atrophic maxillae	N/A	Yes	N/A	N/A	35-50	N/A	ASA-I ,II
Maló <i>et al.</i>	2015	Jaw	324	Edentulous mandibles, with teeth in very poor condition	N/A	Yes	N/A	N/A	35-50	N/A	ASA-I ,II
Maló <i>et al.</i>	2015	both	110	Edentulous arches or arches with hopeless teeth	N/A	N/A	N/A	N/A	30	N/A	ASA-I ,II
Tallarico <i>et al.</i>	2015	both	56	Maxillary edentulism or with failing dentitions	N/A	N/A	N/A	N/A	35	N/A	ASA-I ,II
Tallarico <i>et al.</i>	2015	maxilla	20	Fully edentulous arch, partially edentulous arch in need of extraction	Cawood & Howell (II to V)	N/A	N/A	N/A	35-45	N/A	N/A
Babbush <i>et al.</i>	2016	both	169	Edentulous arches, partially edentulous arch in need of extraction	N/A	Yes	N/A	N/A	N/A	N/A	ASA-I ,II
Niedermaier <i>et al.</i>	2016	both	360	Severely atrophied jaw	Lekholm & Zarb	N/A	N/A	N/A	30	N/A	ASA-I ,II
Sannino <i>et al.</i>	2016	Jaw	85	Edentulous mandibles, with hopeless teeth, sufficient residual bone volume	N/A	N/A	N/A	N/A	N/A	N/A	ASA-I ,II

maier *et al.* (30). Additional data are depicted in table 4. Prosthetic protocols

#### - Immediate and definitive loading

Immediate loading protocols were used after 48 hours in 6 studies (17,21,23,25,33,36), after 24 hours in other studies (22,34,37), and on the same day a minimum of two hours to a maximum of 8 hours after surgery

(5,18,26,29,31,32). Only three studies did not offer information on this aspect. Fourteen studies performed definitive prosthetic loading after between 4-6 months. In contrast, only one study performed definitive loading after two months (25), while two studies performed permanent loading three months after provisional loading (29,30).

**Table 4.** Surgical procedures.

Author	Year	Location	Patient N°	Sedation	Incision	Anatomic Reference	Bone Ridge Reduction	Guided Surgery	Implant length (mm)	Diameter (mm)	Distal Implants Inclination (°)	Torque Surgery (Ncm)	Implant N°	Follow-up (years)	Implant Survival Rates %
Capelli <i>et al.</i>	2007	Both	65	Yes	crestal	open window	N/A	N/A	N/A	N/A	25 - 35	30	342	3	97.6
Francetti <i>et al.</i>	2008	Jaw	68	Yes	N/A	N/A	Yes	Yes	N/A	N/A	30	40-50	248	5	100.
Agliardi <i>et al.</i>	2010	Both	173	Yes	crestal	open window	N/A	N/A	8,5 to 18	N/A	30	50	692	5	98.
Butura <i>et al.</i>	2011	Jaw	219	Yes	crestal	N/A	Yes	N/A	xx to 18	N/A	30	45	857	3	99.6
Maló <i>et al.</i>	2011	Both	245	Yes	N/A	N/A	N/A	Yes	10 to 18	3.75 or 4	30 - 45	32	980	10	94.8
Cavalli <i>et al.</i>	2012	Maxilla	34	Yes	crestal	N/A	Yes	N/A	10 to 15	4	30	40-50	136	5	100.
Crespi <i>et al.</i>	2012	Both	36	N/A	crestal	mental foramina	Yes	Yes	13 to 15	3.75 or 4	30 - 35	40-50	176	3	98.2
Francetti <i>et al.</i>	2012	Both	47	N/A	N/A	mental foramina	N/A	Yes	N/A	4	30	40-50	196	5	100.
Maló <i>et al.</i>	2012	Maxilla	242	Yes	crestal	open window	N/A	Yes	N/A	3,3 to 4	30	35	968	5	98.
Babbush <i>et al.</i>	2013	Both	N/A	Yes°	N/A	N/A	Yes	No	10	3.5	N/A	35	227	3	98.7
Di <i>et al.</i>	2013	Both	69	N/A	N/A	open window / mental foramina	Yes	Yes	10	N/A	30 - 45	35	344	5	96.2.
Balshi <i>et al.</i>	2014	Both	152	N/A	N/A	N/A	N/A	N/A	N/A	N/A	N/A	N/A	800	5	97.5.
Ayna <i>et al.</i>	2015	Jaw	29	N/A	N/A	N/A	N/A	Yes	13 to 15	4	35 - 45	35	116	5	N/A
Browaeys <i>et al.</i>	2015	Both	20	N/A	flapless	N/A	N/A	Yes	10 to 15	3,75 to 4	30 - 40	50	80	3	100.
Francetti <i>et al.</i>	2015	Both	86	N/A	N/A	N/A	N/A	N/A	N/A	N/A	N/A	36	N/A	10	N/A
Lopes <i>et al.</i>	2015	Both	23	N/A	flapless	N/A	Yes	Yes	8,5 to 18	4	30	N/A	92	5	96.6.
Maló <i>et al.</i>	2015	Maxilla	43	Yes	crestal	open window	N/A	Yes	7 to 18	4	30	35-50	172	6	95.
Maló <i>et al.</i>	2015	Jaw	324	Yes	crestal	open window	N/A	Yes	10 to 18	N/A	30° (>45°)	30	1296	7	95.4
Maló <i>et al.</i>	2015	Both	110	N/A	N/A	N/A	N/A	Yes	10 to 18	N/A	30° (>45°)	30	440	5	95.5
Tallarico <i>et al.</i>	2015	Both	56	N/A	N/A	N/A	N/A	Yes	10	N/A	30	35	224	7	98.2
Tallarico <i>et al.</i>	2015	Maxilla	20	N/A	N/A	N/A	N/A	Yes	10 to 13	3,3 or 4	30	35-45	80	5	98.6
Babbush <i>et al.</i>	2016	Both	169	Yes	N/A	N/A	N/A	Yes	N/A	N/A	30	N/A	856	3	99.8
Niedermaier <i>et al.</i>	2016	Both	N/A	N/A	crestal	N/A	Yes	Yes	10 to 15	3.5, 4.3, 5	30	30	2081	7	97.0
Sannino <i>et al.</i>	2016	Jaw	85	N/A	flapless	N/A	N/A	Yes	10	3.5	30 - 40	N/A	340	3	98.5

- Provisional prosthetic material

Most of the reports in the present review showed a preference for acrylic resin materials with different nomenclatures (acrylic resin, high density acrylic, resin based), and in some cases these prostheses were reinforced with a titanium or metal framework (25,31,38) or with titanium cylinders (18,26-28,37). Only 5 studies indicated the number of teeth included in the prostheses (5,17,18,21,23) - the number being 10 to 12 teeth in some studies, without cantilever.

- Definitive prosthetic material

The definitive prostheses were fabricated using CAD-CAM in some studies, or were made with metal-ceramic materials, reinforced with titanium frameworks. Denture extension mainly comprised in 12 teeth, and one study reported the use of zirconia crowns, while other reports described the use of acrylic resin prostheses with a titanium framework and acrylic-resin prosthetic teeth, elaborated with high density acrylic material and titanium

cylinders.

- Abutment type and prosthetic screw tightness

In relation to prosthetic abutment inclination, most of the studies described the use of both tilted and straight types inclined between 17° to 35°, being indicated to compensate the lack of parallelism between implants. Straight and 17° angulated multiunit abutments were frequently used on anterior implants, and 30° angulated abutments were most commonly used on distal implants, as reported by some authors (24,25,33). Data referred to prosthetic screw tightening using a torque controller were provided by a few studies - the applied forces being in the order of 10-20 Ncm (5,17,25,32,33).

- Occlusion control and prosthetic settlement assessment

Many studies treated interferences in excursive dynamic movements through the establishment of centric and lateral contacts within the inter-canine zone, in attempting to secure mutually protected occlusion. Only a



few articles failed to provide information in this regard (24,25,34). In addition, mutually protected occlusion with anterior guidance or balanced occlusion was used in cases of opposing natural dentition, or an FDP and complete removable denture, respectively, as described by Tallarico *et al.* (2016) (38). Other approaches were also described by some authors, considering as static occlusion that comprising central contacts established on all masticatory units but the cantilevers for the first three months (30).

However, two studies described particular methods in comparison with other reports. In effect, Ayna *et al.* (2015) (22) described the use of pressure sensitive film using a software application called Appendant, and Browaeys *et al.* (2015) indicated that evaluation was carried out by a prosthodontist (23).

Prosthetic settlement and implant placement was checked from panoramic and periapical radiographs taken using the parallel projection technique to guide fitting of the prostheses and abutments, though few studies described this procedure (18,27,34,36). Additional data regarding prosthetic protocols are depicted in table 5.

Patient satisfaction was assessed by means of a questionnaire. All patients were satisfied with the phonetic, esthetic, psychological and functional results once treatment was completed (17,25,31). Only one study reported satisfaction assessed on the basis of percentages using a visual analog scale (VAS) for masticatory, phonetic and esthetic outcome (31).

A high degree of patient satisfaction was reported in relation to this clinical procedure (25,33). Patient satisfaction with the all-on-four treatment concept was very high (rated as excellent by 95.6% of the patients)(20).

#### - Mechanical complications

Some authors assessed mechanical complications such as fractures or loosening of prosthetic components. The most frequent prosthetic complication was fracture of the acrylic prostheses, which occurred in 9 clinical studies (further details are provided in Table 5). These problems were resolved by repairing the prostheses, adjusting the occlusion, and manufacturing and using an occlusal nightguard (36). See table 5.

These situations were resolved by retightening the screws, controlling the occlusion and advising the patients to not overload the prostheses (i.e., avoiding food that could require significant chewing effort) (18). Of all the technical and prosthetic complications, the detachment of an element of the definitive prosthesis was the most frequent problem (recorded in 23.2% of the patients) (24,36).

Five studies reported no prosthetic complications (19,21,29,31,32). Most authors reported that such technical and mechanical complications do not affect the survival rate of either implants or prostheses.

#### - Biological complications

The 24 articles yielded information on biological complications related to 11,743 implants placed. Of these implants, 134 failed during the first year, 9 implants failed before two years, and 31 implants failed during an interval of 3-10 years. In total, 175 implants were unsuccessful. (Data not shown).

The lowest reported success rate was 94.8% in 245 patients at 10 years (18). The most frequent complication was the loss of at least one implant. Only two studies reported a cumulative success rate of 100% at implant level (17,33). In turn, the second most frequent complication was the development of peri-implantitis after two years (16,17,27,33,36,38), and some studies reported cases of mucositis (33,36).

These complications were reported without precise definitions or detailed comments on the topic. Other authors (18,24) described cases of infection of at least one implant. There were no permanent lesions, though Francetti *et al.* (2008) (17) reported a case of paresthesia that resolved within 6 months.

The minimum survival rate at 36 months was 97.6% (25). Curiously, Browaeys *et al.* describe a survival rate of 100% in 80 implants (40). On the other hand, Malo *et al.* (18) described long-term survival rates of around 95% in 172 implants in a clinical study with a follow-up ranging from 5-10 years. These were the only authors to report a success rate of 100% in 176 placed implants.

## Discussion

### Principal findings

Settlement misfit in removable complete dentures can cause soreness and patient discomfort, and is a consequence of severe bone resorption/atrophy of the jaws (42), with a direct impact upon patient quality of life (43). The magnitude of these changes is important for decision-making and comprehensive treatment planning (44), and has a considerable impact on tooth replacement therapy, particularly when implant-supported restorations are planned (45).

The all-on-four treatment concept arises as an attempt to allow treatment with affordable time and cost through immediate implant-supported restorations, providing relatively straightforward and predictable treatment in edentulous patients with atrophic jaws. The outcome is favorable in terms of quality of life (9), when compared with the traditional 3-6 months during which the fixtures are protected from premature loading (46,47), requiring second surgery to expose them and connect the transmucosal components, and increasing the time and cost of treatment, as well as patient morbidity.

The present systematic review sheds light upon the therapeutic indications, surgical procedures, prosthetic protocols, patient satisfaction and main complications (both technical and biological) associated to the all-on-four treatment concept, with the aim of clarifying and su-

**Table 5.** Prosthetic protocols.

Author/year	Immediate loading time	Provisional prosthesis material / Number of Teeth	Final prosthetic Loading	Definitive prosthetic material and design	Abutment Type	Prosthetic screws Tightening Torque	Occlusion Control	Prosthetic settle ascertainment	Prosthesis complication
Capelli <i>et al.</i> 2007	48 hours of surgery	Titanium frame-work / Acrylic teeth	2 months	Prosthetic framework with acrylic resin / tightened with gold screws (GoldTite Biomet 3i) Cantilever up to first molar.	Angulated abutments	Torque controller 20Ncm	N/A	Panoramic X-rays	N/A
Francetti <i>et al.</i> 2008	48 hours of surgery	Acrylic / 10 teeth	4-6 months	CAD-CAM Procera® system (Nobel Biocare AB)	Abutments angulated of 30 degrees (MUA®, Nobel Biocare AB)	10 Ncm	N/A	Panoramic X-rays	fracture of the acrylic prosthesis that occurred in seven cases (11%)
Agliardi <i>et al.</i> 2010	No later than 3 hours	Acrylic / 10 teeth	4-6 months	CAD-CAM procera System, (Nobel Biocare, Stockholm, Sweden)	Healing caps / Multiunit abutments	Torque controller 15Ncm	Centric and Lateral contacts (Inter-canine zone)	Panoramic X-rays	fracture acrylic prostheses
Butura <i>et al.</i> 2011	within 2–3 hours postsurgery	Acrylic	4 months	Nobel Biocare Procera bridge guidelines with a milled titanium framework	Straight or angulated multiunit abutments (Nobel Biocare, Yorba Linda, CA, USA)	Torque controller 15Ncm	Centric with group function for laterotrusive and protrusive excursions	CBCT and periapical radiographs	No
Maló <i>et al.</i> 2011	within 2–3 hours postsurgery	High-density acrylic resin / with titanium cylinders / 10 teeth	6 months	Metal-ceramic / with a titanium framework and all-ceramic crowns Metal- acrylic resin, with a titanium framework	Straight multiunit abutments (Nobel Biocare)	N/A	Mimicked the natural dentition	N/A	Fracture or loosening of mechanical and prosthetic components
Cavalli <i>et al.</i> 2012	within 48 hours of surgery	Acrylic/ 10 teeth and no cantilever	6 months	Titanium framework fabricated by means of the CAD-CAM, acrylic pink resin, and composite resin teeth	Multiunit abutments 17° anterior / 30° posterior (MUA, Nobel Biocare AB)	Torque controller 10Ncm	Centric and lateral contacts	Panoramic X-rays	fracture provisional and final
Crespi <i>et al.</i> 2012	24 hour postsurgery	Acrylic resin masticatory surfaces / with metal frameworks Acrylic resin frameworks	3 months	Acrylic resin prostheses with or without a cast metal framework	Angulated abutments (PADSystem, Sweden-Martina) anterior 17° / posterior 30°	N/A	Central contacts established on all masticatory units with Canine/premolar guidance	N/A	no
Francetti <i>et al.</i> 2012	48 hours	Acrylic /10 teeth	4 to 6 months	CAD-CAM Procera® system and consisting of 12 teeth,	Multiunit Abutments angulated 30° (MUA®, Nobel Biocare AB)	N/A	centric and lateral contacts	Panoramic X-rays	No prosthetic failure occurred
Maló <i>et al.</i> 2012	2–3 hours postsurgery	High-density acrylic resin / with titanium cylinders	6 months	Metal ceramic with a titanium framework and all-ceramic crowns / Metal-acrylic resin with a titanium framework and acrylic resin prosthetic teeth	Multiunit abutments (Brahemark System)	N/A	anterior occlusal contacts and canine guidance during lateral movements	Intraoral technique conventional radiograph	fracture or loosening of mechanical and prosthetic components
Babbush <i>et al.</i> 2013	24 hour postsurgery	Acrylic provisional fixed implant prosthesis	N/A	N/A	multiunit abutments	N/A	N/A	N/A	N/A
Di <i>et al.</i> 2013	6 hours	acrylic prostheses without metal frameworks	6 months	12 acrylic resin teeth units with a metal framework	Angulated multiunit abutments (Nobel Biocare)	N/A	The centric and lateral contacts	Panoramic X-rays	Three fixed prosthesis were changed to removable dentures until new implants could be placed in 2 to 3 months
Balshi <i>et al.</i> 2014	N/A	N/A	3 months	N/A	N/A	N/A	N/A	N/A	N/A

**Table 5 (continue).** Prosthetic protocols.

Author/year	Immediate loading time	Provisional prosthesis material / Number of Teeth	Final prosthetic Loading	Definitive prosthetic material and design	Abutment Type	Prosthetic screws Tightening Torque	Occlusion Control	Prosthetic settle ascertainment	Prosthesis complication
Ayna <i>et al.</i> 2015	24 hour postsurgery	Acrylic resin bridge	3 months	Ceramic superstructures	Multiunit Abutments angulated 30°	N/A	Pressure-sensitive film and Appendant software	Periapical digital radiographs /Parallel technique	N/A
Browaeys <i>et al.</i> 2015	within 48 hours of surgery	Resin-based / 10-unit	4 to 4 months	N/A	Multiunit Abutments angulated 30°	N/A	checked by prosthodontist	Panoramic X-rays Periapical radiograph / parallel technique	0
Tallarico <i>et al.</i> 2015	24 hour postsurgery	All-acrylic prostheses without metal frameworks,	4 months	Computer- Aided-Design/Computer-Aided-Manufacturing (CAD/ CAM) titanium or zirconia frameworks was screwed	30° angled multi-unit abutments	N/A	Avoiding any premature contacts. Mutually protected occlusion with anterior guidance or balanced occlusion in cases of opposing natural dentition or opposite implants and complete removable denture respectively	Periapical digital radiographs /Parallel technique	Two prosthetic screws loosening were experienced in the provisional restorations
Babbush <i>et al.</i> 2016	4 hours	N/A	3 months	Milled titanium frame with a wrap-around heat-cured acrylic resin	30° degree angulated multiunit internal abutments (Nobel Biocare)	N/A	N/A	Periapical digital radiographs /Parallel technique	No
Niedermaier <i>et al.</i> 2016	24 hour postsurgery	Acrylic resin prostheses/ 10 or 12 teeth.	3 months	Fully Ceramics-based restoration	Angled Abutments (17° or 30°)	N/A	Static occlusion with central contacts, first 3 months on cantilevers, Dynamic occlusion included canine/premolar guidance, irrespective of the opposite arch conditions.	Periapical digital radiographs /Parallel technique	N/A
Sannino <i>et al.</i> 2016	2-3 hours	Acrylic resin / metal-reinforced	4 months	Acrylic resin or Ceramic as veneering materials. Ceramic (opposite arch natural dentition). Prosthesis frameworks included 12 teeth, One-unit cantilever (≤ 10 mm)	Multiunit abutments (Nobel Biocare) / Straight abutments (Temporary Abutment Non-Engaging, Nobel Biocare)	N/A	All centric and eccentric contacts - provisional / Centric occlusion / Group function Laterotrusive and protrusive excursions - definitive	Panoramic X-rays	No

porting application of the protocol in different clinical situations, and improving understanding and decision making in everyday clinical practice.

Lekholm & Zarb classification was the method to evaluate bone quality most frequently used in by studies included in the present review (39). However, bone quality was only assessed during the implant drilling; no additional data, such as minimum bone quantity available, that may help in clinical decision making was provided by the studies. Only the study of Lopes *et al.* (24) des-

cribes that patients were classified according to surgical difficulty based on the residual ridge dimensions as follows – difficulty being scored as low (residual ridge > 5 mm wide), moderate (irregular residual ridge 4-5 mm wide) or high (irregular residual ridge < 4 mm wide).

However, another classification has been described by Jensen in 2014 (48) and may serve as a complement, helping during treatment indications, in patients receiving immediate full-arch implant retained prostheses following the all-on-four concept.

Mention should be made of the study by Tallarico *et al.* (16), which describes the Cawood & Howell classification as indication criterion, considering discrepancies in the degree of resorption. The study indicates that in patients corresponding to Cawood & Howell class IV, V and VI, the all-on-four treatment concept seems to be a safe, effective and efficient surgical-prosthetic protocol applied to both jaws, avoiding technique-sensitive augmentation procedures (49,50).

Moreover, regarding the indication to perform immediate loading in relation to insertion torque, the present review found the implants to be inserted with a final torque between 30-50 Ncm. The insertion torque is frequently enhanced through implant site under-drilling by avoiding the countersink to maximize implant stability (5). This approach is biologically plausible due to the fact that mechanical stimulation around a recently placed implant positively modulates the release of bone mediators around immediately loaded implants.

Malo *et al.* (2011) described the protocol for the insertion of implants following standard procedures, except that under-preparation was used to achieve an insertion torque of at least 35 Ncm before final seating of the implant. The authors showed this to be typically done by full drill depth with a 2-mm twist drill followed by step drills of 2.4/2.8 mm and 3.2/3.6 mm (depending on bone density). In cases of high bone density, 3.8/4.2 mm step drills were used only in cortical bone. The implant neck was aimed to be positioned at bone level, and bicortical anchorage was established whenever possible (26).

However, some authors indicate that loading dental implants indiscriminately and immediately is not safe because of potentially unfavorable stress distribution and a negative cellular response under such high stress during early healing, when the implants are not splinted, as in unsplinted implants in dental overdentures or partial fixed dental prostheses (52). Moreover, insertion of implants with high torque following an under-drilling protocol - commonly used for immediate loading - may reduce crestal bone-to-implant contact in the early healing stages, as recently demonstrated in a pre-clinical study. However, more prospective clinical evidence is needed to confirm this (53).

In relation to the surgical procedures used, many authors administer local anesthesia based on the infiltration technique, though there has also been a description of sedation (via the oral or intravenous route) with local anesthesia. It is important to consider that sedation with benzodiazepines during surgical procedures such as third molar extractions is associated to anesthetic complications in adolescents, mainly among those administered diazepam, with a 50% increase in the risk of adverse complications (54). On the other hand, no study has reported complications related to the sedation procedure during implant surgery following the all-on-four

treatment concept.

In our opinion, this is a relevant topic, since Flanagan (2004) indicated that benzodiazepines such as triazolam are contraindicated in pregnant or nursing patients, and well as in individuals who consume alcohol or are under treatment with macrolide antibiotics, certain protease inhibitors, psychotropic agents, ketoconazole, itraconazole, nefazodone, or other medications that impair oxidative metabolism mediated by the cytochrome P450 3A (CYP 3A isoenzyme) metabolic pathway. It is suggested that triazolam should be used with caution in patients who consume grapefruit juice or receive cyclosporines and other drugs such as calcium channel blockers including nifedipine, verapamil, and diltiazem (55). Sedation is an interesting topic for future studies.

Regarding the extent of the surgical incision, it has been performed from the first molar to the same piece on the contralateral side, both in maxilla and mandible. On the other hand, some authors prefer to perform a vertical distal incision to relieve the flap (5,19,25), allowing improved access to the surgical site. After flap reflection and detection of the mental foramina, the length of the mental nerve loop and the shape of the bone were assessed using an atraumatic instrument, in order to determine the ideal angulation of the posterior implants.

However, nowadays the trend it is to minimize patient morbidity. In this sense, some authors have introduced the concept of flapless surgery through the use of prefabricated and customized guides based on stereolithographic casts, in an attempt to enhance accuracy during surgery and safely avoid the need for critical anatomical repairs (56).

Some authors report the use of guided surgery to obtain optimal insertion with adequate angle inclination - this being an affordable choice for full-arch fixed restorations with immediate loading. However, associated complications such as implant loss, prosthetic or surgical guide fractures, and low primary stability are often observed, and there is a learning curve for ensuring treatment success, as recently reported by a systematic review (57).

Regarding implant inclination, the reported angulations vary between 30 to 45 degrees, although this depends on the anatomical location (18-20,22,31). The use of tilted implants to support fixed partial and full-arch prostheses for the rehabilitation of edentulous jaws can be considered a predictable technique, with an excellent prognosis over the short and middle term (58), though it has been suggested that differences in angulation of dental implants might not affect implant survival or marginal bone loss (59).

Since primary stability plays a critical role in osseointegration, a greater insertion torque is more desirable, and shows better effects if the implants are splinted through a full-arch restoration with immediate loading than when single crowns are considered, where the effects prove

risky for implant survival (60).

The insertion torques reported are heterogeneous, there are reports indicating that around 25 at 50 N/cm were applied, moreover the use of ISQ values to assess implant stability were not described between studies. These data do not seem to exert an effect upon dental implant survival (61). However, excess insertion torque may possibly cause wearing on the implant surface, generating a foreign body reaction due to titanium debris and ions released from the surface (62).

The present review indicates that all compromised teeth were extracted, and sockets were carefully debrided, before placement of the implants (5). Subsequently, the ridge crest was trimmed to remove any sharp edges, as reported by Ping Di *et al.* (20). This approach has been optimized through the use of stereolithographic models, as commented above (56).

However, it is important to consider the reasons for tooth extraction, since previous reports point to a critical role of periodontitis as a contributor to mucositis and peri-implantitis, which seems to be related to implant loss (63).

The most frequent prosthetic complication was fracture of the acrylic prostheses - such situations being resolved through relining and occlusion adjustment, with the use of an occlusal nightguard (36) - as well as prosthetic screw losses, which are resolved by retightening the screws, controlling occlusion and advising the patients to not overload the prostheses (18). With regard to the technical and prosthetic complications, the detachment of an element of the definitive prosthesis was the most frequent problem (recorded in 23.2% of the patients) according to two studies (24,36). These observations are consistent with the results of a recent study on tooth fractures in fixed full-arch implant-supported acrylic resin prostheses. The authors concluded that such fractures are a common complication, and that several factors are more directly associated to the need for mechanical maintenance (64). These authors also reported that fractures were frequently observed when the opposing arch included only natural teeth, and were more common than in the case of full dentures or implant-supported overdentures, due to the greater force these patients can apply, as well as to the abrasiveness of the natural enamel or the fixed ceramic prostheses that could form part of the arch. In cases with full arch implant supported prostheses in both arches, a high incidence of fractures has been described, which could be due to reduced proprioception (64).

The quality of the evidence in this interesting topic in implant dentistry requires more clinical trials, with a good design and sample size estimation, and adequate follow-up without sample attrition, in order to try to answer the questions related to the advantages of this treatment referred mainly to implant survival rates and biological complications that are poorly described in the

available literature. Consideration is also required of the patient-related outcomes (Proms) to compliment surrogate clinical outcomes, because in the present systematic review only three studies (17,25,31) assessed patient satisfaction using questionnaires and visual analog scales.

## Conclusions

The all-on-four treatment concept offers a predictable way to treat the atrophic jaw in patients that do not prefer regenerative procedures, which increase morbidity and the treatment fees. The results obtained indicate a survival rate for more than 24 months of 99.8%.

The open window technique to ascertain the anterior wall of the sinus allows adequate implant insertion, and in the jaw to denude the emergence of the mental foramina. Under-preparation of the implant bed was performed to obtain better primary stability, avoiding countersink in cortical bone.

This protocol may be performed through guided surgery following the flapless approach or using the open flap approach with a metallic surgical guide to enhance accuracy and ensure adequate positioning and inclination of distal implants.

Prosthetic complications such as acrylic fracture or the detachment of prosthetic parts were frequently reported. Moreover, acrylic resin materials, with or without reinforced titanium or metal structure, were preferentially used in definitive prostheses. The main biological complications (e.g., peri-implantitis) were reported in few patients after a mean follow-up of two years.

However, current evidence is limited due the scarcity of information referred to methodological quality, a lack of adequate follow-up, and sample attrition. Adequate definition of the success / survival criteria is thus necessary, due the high prevalence of peri-implant diseases.

## References

1. Malo P, Rangert B, Dvarsater L. Immediate function of Branemark implants in the esthetic zone: a retrospective clinical study with 6 months to 4 years of follow-up. *Clin Implant Dent Relat Res* 2000;2(3):138-146.
2. Malo P, Rangert B, Nobre M. "All-on-Four" immediate-function concept with Branemark System implants for completely edentulous mandibles: a retrospective clinical study. *Clin Implant Dent Relat Res* 2003;5 Suppl 1:2-9.
3. Malo P, Friberg B, Polizzi G, Gualini F, Vighagen T, Rangert B. Immediate and early function of Branemark System implants placed in the esthetic zone: a 1-year prospective clinical multicenter study. *Clin Implant Dent Relat Res* 2003;5 Suppl 1:37-46.
4. Brånemark PI, Engstrand P, Ohnell LO, Grånndahl K, Nilsson P, Hagberg K, et al. Brånemark Novum: a new treatment concept for rehabilitation of the edentulous mandible. Preliminary results from a prospective clinical follow-up study. *Clin Implant Dent Relat Res* 1999;1(1):2-16.
5. Agliardi E, Clerico M, Ciancio P, Massironi D. Immediate loading of full-arch fixed prostheses supported by axial and tilted implants for the treatment of edentulous atrophic mandibles. *Quintessence Int* 2010 Apr;41(4):285-293.
6. Agliardi EL, Pozzi A, Stappert CF, Benzi R, Romeo D, Gherlone E. Immediate fixed rehabilitation of the edentulous maxilla: a prospective



- clinical and radiological study after 3 years of loading. *Clin Implant Dent Relat Res* 2014 Apr;16(2):292-302.
7. Chrcanovic BR, Albrektsson T, Wennerberg A. Immediate non-functional versus immediate functional loading and dental implant failure rates: a systematic review and meta-analysis. *J Dent* 2014 Sep;42(9):1052-1059.
  8. Chrcanovic BR, Albrektsson T, Wennerberg A. Immediately loaded non-submerged versus delayed loaded submerged dental implants: a meta-analysis. *Int J Oral Maxillofac Surg* 2015 Apr;44(4):493-506.
  9. Patzelt SB, Bahat O, Reynolds MA, Strub JR. The all-on-four treatment concept: a systematic review. *Clin Implant Dent Relat Res* 2014 Dec;16(6):836-855.
  10. Derks J, Tomasi C. Peri-implant health and disease. A systematic review of current epidemiology. *J Clin Periodontol* 2015 Apr;42 Suppl 16:S158-71.
  11. Derks J, Schaller D, Hakansson J, Wennstrom JL, Tomasi C, Berglund T. Peri-implantitis - onset and pattern of progression. *J Clin Periodontol* 2016 Apr;43(4):383-388.
  12. Moher D, Altman DG, Liberati A, Tetzlaff J. PRISMA statement. *Epidemiology* 2011 Jan;22(1):128; author reply 128.
  13. Shea BJ, Hamel C, Wells GA, Bouter LM, Kristjansson E, Grimshaw J, et al. AMSTAR is a reliable and valid measurement tool to assess the methodological quality of systematic reviews. *J Clin Epidemiol* 2009 Oct;62(10):1013-1020.
  14. GA Wells, B Shea, D O'Connell, J Peterson, V Welch, M Losos, P Tugwell. The Newcastle - Scale for assessing the quality of nonrandomised studies in meta-analyses.pdf. Available at: <http://www.medicine.mcgill.ca/rtamblyn/Readings/The Newcastle - Scale for assessing the quality of nonrandomised studies in meta-analyses.pdf>. Accessed 10/01/2016, 2016.
  15. Higgins JP, Altman DG, Gotzsche PC, Juni P, Moher D, Oxman AD, et al. The Cochrane Collaboration's tool for assessing risk of bias in randomised trials. *BMJ* 2011 Oct 18;343:d5928.
  16. Tallarico M, Meloni SM, Canullo L, Caneva M, Polizzi G. Five-Year Results of a Randomized Controlled Trial Comparing Patients Rehabilitated with Immediately Loaded Maxillary Cross-Arch Fixed Dental Prosthesis Supported by Four or Six Implants Placed Using Guided Surgery. *Clin Implant Dent Relat Res* 2015 Oct 7.
  17. Francetti L, Agliardi E, Testori T, Romeo D, Taschieri S, Fabbro MD. Immediate rehabilitation of the mandible with fixed full prosthesis supported by axial and tilted implants: Interim results of a single cohort prospective study. *Clin Implant Dent Relat Res* 2008 ;10(4):255-263.
  18. Malo P, de Araujo Nobre M, Lopes A, Moss SM, Molina GJ. A longitudinal study of the survival of All-on-4 implants in the mandible with up to 10 years of follow-up. *J Am Dent Assoc* 2011 Mar;142(3):310-320.
  19. Crespi R, Vinci R, Cappare P, Romanos GE, Gherlone E. A clinical study of edentulous patients rehabilitated according to the "all on four" immediate function protocol. *Int J Oral Maxillofac Implants* 2012 Mar-Apr;27(2):428-434.
  20. Di P, Lin Y, Li JH, Luo J, Qiu LX, Chen B, et al. The All-on-Four implant therapy protocol in the management of edentulous Chinese patients. *Int J Prosthodont* 2013 Nov-Dec;26(6):509-516.
  21. Francetti L, Romeo D, Corbella S, Taschieri S, Del Fabbro M. Bone level changes around axial and tilted implants in full-arch fixed immediate restorations. Interim results of a prospective study. *Clin Implant Dent Relat Res* 2012 Oct;14(5):646-654.
  22. Ayna M, Gulsels A, Acil Y. Comprehensive Comparison of the 5-Year Results of All-on-4 Mandibular Implant Systems With Acrylic and Ceramic Suprastructures. *J Oral Implantol* 2015 Dec;41(6):675-683.
  23. Browaeys H, Dierens M, Ruyffelaert C, Matthijs C, De Bruyn H, Vandeweghe S. Ongoing Crestal Bone Loss around Implants Subjected to Computer-Guided Flapless Surgery and Immediate Loading Using the All-on-4(R) Concept. *Clin Implant Dent Relat Res* 2015 Oct;17(5):831-843.
  24. Lopes A, Malo P, de Araujo Nobre M, Sanchez-Fernandez E. The NobelGuide(R) All-on-4(R) Treatment Concept for Rehabilitation of Edentulous Jaws: A Prospective Report on Medium- and Long-Term Outcomes. *Clin Implant Dent Relat Res* 2015 Oct;17 Suppl 2:e406-16.
  25. Capelli M, Zuffetti F, Del Fabbro M, Testori T. Immediate rehabilitation of the completely edentulous jaw with fixed prostheses supported by either upright or tilted implants: a multicenter clinical study. *Int J Oral Maxillofac Implants* 2007 Jul-Aug;22(4):639-644.
  26. Malo P, de Araujo Nobre M, Lopes A, Francischone C, Rigolizzo M. "All-on-4" immediate-function concept for completely edentulous maxillae: a clinical report on the medium (3 years) and long-term (5 years) outcomes. *Clin Implant Dent Relat Res* 2012 May;14 Suppl 1:e139-50.
  27. Malo P, de Araujo Nobre MA, Lopes AV, Rodrigues R. Immediate loading short implants inserted on low bone quantity for the rehabilitation of the edentulous maxilla using an All-on-4 design. *J Oral Rehabil* 2015 Aug;42(8):615-623.
  28. Malo P, Araujo Nobre MD, Lopes A, Rodrigues R. Double Full-Arch Versus Single Full-Arch, Four Implant-Supported Rehabilitations: A Retrospective, 5-Year Cohort Study. *J Prosthodont* 2015 Jun;24(4):263-270.
  29. Babbush CA, Kanawati A, Kotsakis GA. Marginal Bone Stability Around Tapered, Platform-Shifted Implants Placed with an Immediately Loaded Four-Implant-Supported Fixed Prosthetic Concept: A Cohort Study. *Int J Oral Maxillofac Implants* 2016 May-Jun;31(3):643-650.
  30. Niedermaier R, Stelzle F, Riemann M, Bolz W, Schuh P, Wachtel H. Implant-Supported Immediately Loaded Fixed Full-Arch Dentures: Evaluation of Implant Survival Rates in a Case Cohort of up to 7 Years. *Clin Implant Dent Relat Res* 2016 May 15.
  31. Sannino G, Barlattani A. Straight Versus Angulated Abutments on Tilted Implants in Immediate Fixed Rehabilitation of the Edentulous Mandible: A 3-Year Retrospective Comparative Study. *Int J Prosthodont* 2016 May-Jun;29(3):219-226.
  32. Butura CC, Galindo DF, Jensen OT. Mandibular All-On-Four Therapy Using Angled Implants: A Three-Year Clinical Study of 857 Implants in 219 Jaws. *Oral Maxillofac Surg Clin North Am* 2011 ;23(2):289-300.
  33. Cavalli N, Barbaro B, Spasari D, Azzola F, Ciatti A, Francetti L. Tilted implants for full-arch rehabilitations in completely edentulous maxilla: a retrospective study. *Int J Dent* 2012;2012:180379.
  34. Babbush CA, Kanawati A, Brokloff J. A new approach to the All-on-Four treatment concept using narrow platform NobelActive implants. *J Oral Implantol* 2013 ;39(3):314-325.
  35. Balshi TJ, Wolfinger GJ, Schlauch RW, Balshi SF. A retrospective analysis of 800 Branemark System implants following the All-on-Four protocol. *J Prosthodont* 2014 Feb;23(2):83-88.
  36. Francetti L, Corbella S, Taschieri S, Cavalli N, Del Fabbro M. Medium- and Long-Term Complications in Full-Arch Rehabilitations Supported by Upright and Tilted Implants. *Clin Implant Dent Relat Res* 2015 Aug;17(4):758-764.
  37. Malo P, de Araujo Nobre M, Lopes A, Ferro A, Gravito I. All-on-4(R) Treatment Concept for the Rehabilitation of the Completely Edentulous Mandible: A 7-Year Clinical and 5-Year Radiographic Retrospective Case Series with Risk Assessment for Implant Failure and Marginal Bone Level. *Clin Implant Dent Relat Res* 2015 Oct;17 Suppl 2:e531-41.
  38. Tallarico M, Canullo L, Pisano M, Penarrocha-Oltra D, Penarrocha-Oltra M, Meloni SM. An up to 7-year retrospective analysis of biologic and technical complication with the All-on-4 concept. *J Oral Implantol* 2015 Dec 11.
  39. Lekholm U ZG. Patient selection and preparation In: Branemark PI, Zarb GA, Albrektsson TS, eds. *Proceedings of the Tissue Integrated Prostheses: Osseointegration in Clinical Dentistry*. In: Branemark PI, Zarb GA, Albrektsson TS, editor. ; 1985. p. 199-209.
  40. Browaeys H, Dierens M, Ruyffelaert C, Matthijs C, De Bruyn H, Vandeweghe S. Ongoing Crestal Bone Loss around Implants Subjected to Computer-Guided Flapless Surgery and Immediate Loading Using the All-on-4(R) Concept. *Clin Implant Dent Relat Res* 2015

- Oct;17(5):831-843.
41. Landis JR, Koch GG. The measurement of observer agreement for categorical data. *Biometrics* 1977 Mar;33(1):159-174.
  42. Sivaramkrishnan G, Sridharan K. Comparison of implant supported mandibular overdentures and conventional dentures on quality of life: A systematic review and meta-analysis of randomized controlled studies. *Aust Dent J* 2016 Feb 2.
  43. Gerritsen AE, Allen PF, Witter DJ, Bronkhorst EM, Creugers NH. Tooth loss and oral health-related quality of life: a systematic review and meta-analysis. *Health Qual Life Outcomes* 2010 Nov 5;8:126-7525-8-126.
  44. Tan WL, Wong TL, Wong MC, Lang NP. A systematic review of post-extraction alveolar hard and soft tissue dimensional changes in humans. *Clin Oral Implants Res* 2012 Feb;23 Suppl 5:1-21.
  45. Seibert JS, Salama H. Alveolar ridge preservation and reconstruction. *Periodontol* 2000 1996 Jun;11:69-84.
  46. Branemark PI, Hansson BO, Adell R, Breine U, Lindstrom J, Hallen O, et al. Osseointegrated implants in the treatment of the edentulous jaw. Experience from a 10-year period. *Scand J Plast Reconstr Surg Suppl* 1977;16:1-132.
  47. Adell R, Lekholm U, Rockler B, Branemark PI. A 15-year study of osseointegrated implants in the treatment of the edentulous jaw. *Int J Oral Surg* 1981 Dec;10(6):387-416.
  48. Jensen OT. Complete arch site classification for all-on-4 immediate function. *J Prosthet Dent* 2014 oct;112(4):741-751.
  49. Avramiou M, Mericske-Stern R, Blatz MB, Katsoulis J. Virtual implant planning in the edentulous maxilla: criteria for decision making of prosthesis design. *Clin Oral Implants Res* 2013 Aug;24 Suppl A100:152-159.
  50. Papadimitriou DE, Salari S, Gannam C, Gallucci GO, Friedland B. Implant-prosthetic classification of the edentulous jaw for treatment planning with fixed rehabilitations. *Int J Prosthodont* 2014 Jul-Aug;27(4):320-327.
  51. Prati AJ, Casati MZ, Ribeiro FV, Cirano FR, Pastore GP, Pimentel SP, et al. Release of bone markers in immediately loaded and nonloaded dental implants: a randomized clinical trial. *J Dent Res* 2013;92(12 Suppl):161S-7S.
  52. Barndt P, Zhang H, Liu F. Immediate loading: from biology to biomechanics. Report of the Committee on Research in fixed Prosthodontics of the American Academy of fixed Prosthodontics. *J Prosthet Dent* 2015 Feb;113(2):96-107.
  53. Cohen O, Ormianer Z, Tal H, Rothamel D, Weinreb M, Moses O. Differences in crestal bone-to-implant contact following an under-drilling compared to an over-drilling protocol. A study in the rabbit tibia. *Clin Oral Investig* 2016 Mar 2.
  54. Inverso G, Resnick CM, Gonzalez ML, Chuang SK. Anesthesia Complications of Diazepam Use for Adolescents Receiving Extraction of Third Molars. *J Oral Maxillofac Surg* 2016 Jun;74(6):1140-1144.
  55. Flanagan D. Oral triazolam sedation in implant dentistry. *J Oral Implantol* 2004;30(2):93-97.
  56. Faeghi Nejad M, Prousaefs P, Lozada J. Combining guided alveolar ridge reduction and guided implant placement for all-on-4 surgery: A clinical report. *J Prosthet Dent* 2016 Jun;115(6):662-667.
  57. Moraschini V, Velloso G, Luz D, Barboza EP. Implant survival rates, marginal bone level changes, and complications in full-mouth rehabilitation with flapless computer-guided surgery: a systematic review and meta-analysis. *Int J Oral Maxillofac Surg* 2015 Jul;44(7):892-901.
  58. Del Fabbro M, Ceresoli V. The fate of marginal bone around axial vs. tilted implants: a systematic review. *Eur J Oral Implantol* 2014 Summer;7 Suppl 2:S171-89.
  59. Chrcanovic BR, Albrektsson T, Wennerberg A. Tilted versus axially placed dental implants: a meta-analysis. *J Dent* 2015 Feb;43(2):149-170.
  60. Sanz-Sánchez I, Sanz-Martín I, Figuero E, Sanz M. Clinical efficacy of immediate implant loading protocols compared to conventional loading depending on the type of the restoration: a systematic review. *Clin Oral Implants Res* 2015;26(8):964-982.
  61. De Santis D, Cucchi A, Rigoni G, Longhi C, Nocini PF. Relationship Between Primary Stability and Crestal Bone Loss of Implants Placed with High Insertion Torque: A 3-Year Prospective Study. *Int J Oral Maxillofac Implants* 2016 Sep-Oct;31(5):1126-1134.
  62. Albrektsson T, Canullo L, Cochran D, De Bruyn H. "Peri-Implantitis": A Complication of a Foreign Body or a Man-Made "Disease". Facts and Fiction. *Clin Implant Dent Relat Res* 2016 Aug;18(4):840-849.
  63. Roos-Jansaker AM, Lindahl C, Renvert H, Renvert S. Nine- to fourteen-year follow-up of implant treatment. Part I: implant loss and associations to various factors. *J Clin Periodontol* 2006 Apr;33(4):283-289.
  64. Ventura J, Jimenez-Castellanos E, Romero J, Enrile F. Tooth Fractures in Fixed Full-Arch Implant-Supported Acrylic Resin Prostheses: A Retrospective Clinical Study. *Int J Prosthodont* 2016 Mar-Apr;29(2):161-165.
  65. Gherlone EF, Ferrini F, Crespi R, Gastaldi G, Cappare P. Digital impressions for fabrication of definitive "all-on-four" restorations. *Implant Dent* 2015 Feb;24(1):125-129.
  66. Gherlone E, Cappare P, Vinci R, Ferrini F, Gastaldi G, Crespi R. Conventional Versus Digital Impressions for "All-on-Four" Restorations. *Int J Oral Maxillofac Implants* 2016 Mar-Apr;31(2):324-330.
  67. Jensen OT, Cottam JR, Ringeman JL, Graves S, Beatty L, Adams MW. Angled dental implant placement into the vomer/nasal crest of atrophic maxillae for All-on-Four immediate function: a 2-year clinical study of 100 consecutive patients. *The International journal of oral & maxillofacial implants* 2014;29(1):e30-5.
  68. Krennmair G, Seemann R, Weinlander M, Krennmair S, Piehslinger E. Clinical outcome and peri-implant findings of four-implant-supported distal cantilevered fixed mandibular prostheses: five-year results. *Int J Oral Maxillofac Implants* 2013 May-Jun;28(3):831-840.
  69. Krennmair S, Weinlander M, Malek M, Forstner T, Krennmair G, Stimmelmayer M. Mandibular Full-Arch Fixed Prostheses Supported on 4 Implants with Either Axial Or Tilted Distal Implants: A 3-Year Prospective Study. *Clin Implant Dent Relat Res* 2016 Apr 28.
  70. Hinze M, Thalmair T, Bolz W, Wachtel H. Immediate loading of fixed provisional prostheses using four implants for the rehabilitation of the edentulous arch: a prospective clinical study. *Int J Oral Maxillofac Implants* 2010 Sep-Oct;25(5):1011-1018.
  71. Hjalmarsson L, Smedberg JI, Pettersson M, Jemt T. Implant-level prostheses in the edentulous maxilla: a comparison with conventional abutment-level prostheses after 5 years of use. *Int J Prosthodont* 2011;24(2):158-167.
  72. Agliardi EL, Francetti L, Romeo D, Del Fabbro M. Immediate rehabilitation of the edentulous maxilla: preliminary results of a single-cohort prospective study. *Int J Oral Maxillofac Implants* 2009 Sep-Oct;24(5):887-895.
  73. Agliardi EL, Pozzi A, Stappert CF, Benzi R, Romeo D, Gherlone E. Immediate fixed rehabilitation of the edentulous maxilla: a prospective clinical and radiological study after 3 years of loading. *Clin Implant Dent Relat Res* 2014 Apr;16(2):292-302.
  74. Rosen A, Gynther G. Implant treatment without bone grafting in edentulous severely resorbed maxillas: a long-term follow-up study. *J Oral Maxillofac Surg* 2007 May;65(5):1010-1016.

#### Conflict of Interest

The authors have declared that no conflict of interest exist.